Case Report Hemichorea-Hemiballismus in a Patient With a Large Right Cerebellopontine Angle Meningioma: A Case Report

Gholamreza Vadiee¹ 💿, Zahra Eghlidos² 💿, Seyed Ali Hosseini² 💿, Amir Rezakhah^{1*} 💿

1. Department of Neurosurgery, School of Medicine, Urmia University of Medical Sciences, Urmia, Iran

2. Student Research Committee, Shiraz University of Medical Sciences, Shiraz, Iran



Citation Vadiee G, Eghlidos Z, Hosseini SA, Rezakhah A. Hemichorea-Hemiballismus in a Patient With a Large Right Cerebellopontine Angle Meningioma: A Case Report. Iran J Neurosurg. 2022; 8:E6. http://dx.doi.org/10.32598/irjns.8.6

doj http://dx.doi.org/10.32598/irjns.8.6

\odot \odot

Article info:

Received: 14 Jan 2022 Accepted: 30 Jan 2022 Available Online: 16 Jul 2022

Keywords:

Brain tumor, Cerebellopontine angle, Dystonia, Meningioma, Movement disorder

ABSTRACT

Background and Importance: Movement disorders caused by meningiomas in the Cerebellopontine Angle (CPA) region are yet to be reported. This case report emphasizes the importance of careful imaging studies and examinations for patients presenting with movement disorders, even for benign tumors and less common etiologies.

Case Presentation: A 45-year-old woman presented with irregular, involuntary, shortterm, transient, and unpredictable movements in the right upper and lower limbs since several months before, which conformed to the hemispheric pattern of the hemichoreahemiballismus type. Despite these issues, the main complaints of the patient were severe headaches, convulsions, blurred vision, and intermittent altered consciousness. Upon physical examination, abnormal movements of the right face and right upper and lower limbs were apparent. Dystonia was noted in the patient's upper limbs. On brain MRI, a homogeneous mass 3.5 cm in diameter was found in the patient's right CPA, with compressive effects on the pons and medulla. The diagnosis of meningioma was made, and an excellent outcome was achieved following resection.

Conclusion: Although meningiomas are usually considered benign tumors, they can, as noted in this case report, exert mechanical mass effects on adjacent structures following gradual enlargement. This can lead to various movement disorders, even in unusual locations. Hence, all patients with movement disorders must be examined thoroughly, with the neurological examination being of utmost importance. The present case itself illustrates the variety of causes and manifestations of movement disorders, particularly dystonia and hemiballismus secondary to benign meningioma, even in less common sites.

* Corresponding Author: Amir Rezakhah, MD. Address: Department of Neurosurgery, School of Medicine, Urmia University of Medical Sciences, Urmia, Iran Tel: +98 (917) 6758210 E-mail: amirrezakhah@yahoo.com



Highlights

- We present the first report of hemichorea-hemiballismus caused by a CPA meningioma.
- This benign tumor gradually exerted mechanical mass effects on adjacent structures.
- A thorough neurological examination is essential in cases of movement disorder.

Plain Language Summary

A meningioma is a benign type of brain tumor. Meningiomas (previously known as meningeal neoplasms) are the most common primary intracranial tumors in adults. Although intracranial meningiomas can rarely cause movement disorders, meningiomas of the Cerebellopontine Angle (CPA) region are yet to be reported as a cause of movement disorder. The present study reports the first case of its kind. A 45-year-old woman complained of convulsion, headache, blurred vision, and intermittent changes in consciousness. Upon examination, irregular, involuntary, short-term, transient, unpredictable movements were seen in the right face and right upper and lower limbs, which had commenced several months beforehand. After a thorough workup, we diagnosed her with a 3.5-cm meningioma of the CPA, which caused symptoms due to compressing nearby structures. After resecting the mass, an excellent outcome was achieved, with no movement disorders being recorded during follow-up. In this case report, we emphasize the importance of taking into account rare causes of movement disorders, especially when faced with a wide range of signs and symptoms. Although meningiomas are usually considered benign tumors, they can, as noted in the case report, exert mechanical mass effects on adjacent structures following gradual enlargement. Hence, all patients with movement disorders must be examined thoroughly, with the neurological examination being of utmost importance.

1. Background and Importance

eningiomas (previously known as meningeal neoplasms) are the most common primary intracranial tumors in adults [1]. Meningiomas account for about 33% of all intracranial neoplasms incidentally diagnosed via radiologi-

cal imaging; when considering symptomatic cases, this percentage drops to 15% of such neoplasms. Meningiomas are two to three times more common in middle-aged women than in their male counterparts [2]. Although brain tumors are rarely associated with movement abnormalities, they may rarely be associated with movement disorders, such as parkinsonism, chorea, hemiballismus, and dystonia [3, 4]. Our focus in this report was on movement disorders of the hemichorea-hemiballismus type.

Chorea, derived from the Greek word that means dance, refers to irregular, fast, involuntary movements that can occur anywhere in the body [5]. As the pathophysiology of chorea is not fully understood, the classification of sporadic chorea is based on its etiology [6]. The etiologies include brain lesions secondary to inherited disease, structural brain lesions, electrolyte imbalances, hypoglycemia, vascular disorders, infections, drugs, and autoimmune diseases [5, 7-9]. If these movements are limited to one side of the body, they are referred to as hemichorea [5].

Hemiballismus, which is a type of chorea, involves the extensive, violent, involuntary movements of one limb or multiple limbs on one side of the body. This condition has various causes, the most common of which are vascular conditions, including strokes involving the middle cerebral or posterior cerebral arteries and non-ketotic hyperglycemia [10, 11]. In this report, we investigated a case of large right cerebellopontine meningioma with compressive effects on the medulla and pons accompanied by hemichorea-hemiballismus.

2. Case Presentation

A 45-year-old woman presented with abnormal movements of the right upper and lower limbs commencing several months beforehand. However, the main complaints of the patient were severe headaches (non-responsive to analgesics), convulsions, blurred vision, and intermittent altered consciousness; she was referred to our center for further examination. Upon physical examination, abnormal movements of the right face and right upper and lower limbs were apparent. The patient's right hand was kept in a dystonic posture during

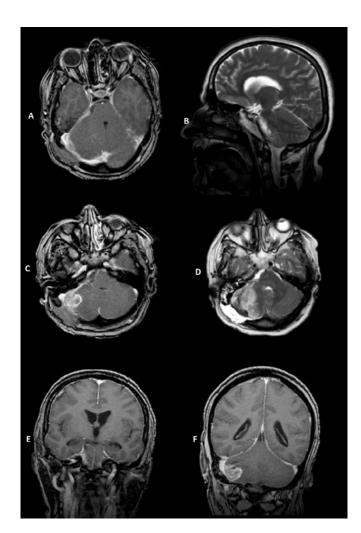

Figure 1. Preoperative brain magnetic resonance imaging



(A) T1-weighted transverse section; (B) T2-weighted sagittal section; (C) T1-weighted transverse section with contrast; (D) T2-weighted transverse section with contrast; (E) T1-weighted coronal section; (F) T1-weighted coronal section with contrast. A homogenous mass of 3.5 cm in diameter is seen in the patient's right cerebellopontine angle; the mass is laterally attached to the tip of the petrous bone and anteriorly attached to the clivus bone. It has compressive effects on the pons and medulla, causing these structures to shift to the left. There is no edema surrounding the tumor.

Vadiee G. et al. CPA Meningioma Plus Hemichorea-Hemiballismus. Iran J Neurosurg. 2022; 8:E6

the examination and while walking. The patient would smile suddenly during the examination for no apparent reason. According to the nurses' reports and the patient's companions, there were no irregular movements while sleeping. On examination, however, there were no other findings related to cognitive-functional pathologies. There was no family history of similar illness and no other congenital diseases were found in the patient's history. The movement symptoms had developed slowly. The patient and her companions were unable to recall the precise onset of the involuntary movements, the site, from which they commenced, and the manner, in which they appeared. Upon admission, the vital signs of the patient were as follows: BP (blood pressure): 130/80; HR (heart rate): 75; RR (respiratory rate): 15; O2 SAT (oxygen saturation): 98%. On brain magnetic resonance imaging (MRI), a homogenous mass of 3.5 cm in diameter was found in the patient's right CPA; the mass was laterally attached to the tip of the petrous bone and anteriorly attached to the clivus bone. It had compressive effects on the pons and medulla, causing these structures to shift to the left. There was no edema surrounding the tumor (Figures 1 and 2).

A diagnosis of meningioma was made for the patient. The patient's EEG (electroencephalogram) was normal. All tests and investigations, including complete blood count (CBC), electrolytes, ESR, ANA, RF, TSH (erythrocyte sedimentation rate, anti-nuclear antibody, rheumatoid factor, thyroid-stimulating hormone) and antiphospholipid AB were reported as normal. After considering the risks and benefits of surgery and discussing the options



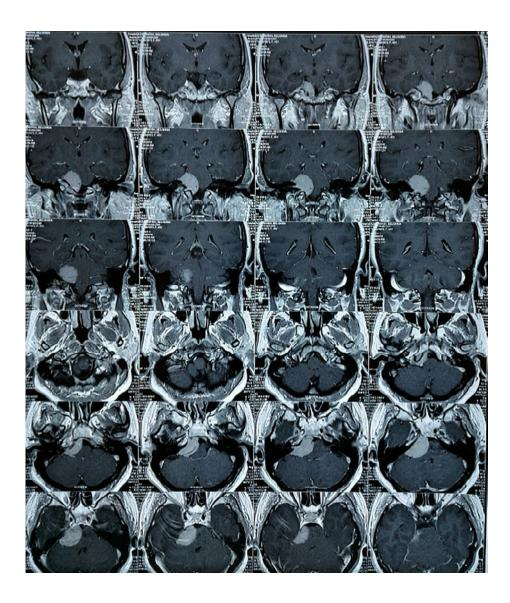

Figure 2. Further T1-weighted, contrast-enhanced sections of the preoperative brain MRI



A homogenous mass of 3.5 cm in diameter is seen in the patient's right cerebellopontine angle; the mass is laterally attached to the tip of the petrous bone and anteriorly attached to the clivus bone. It has compressive effects on the pons and medulla, causing these structures to shift to the left. There is no edema surrounding the tumor.

and possible outcomes with the patient, mass resection surgery was selected and performed. The patient's movement disorders completely resolved immediately after the operation during admission to the neurosurgery ward. For follow-up, the patient was examined in the clinic one and two months after surgery. No movement disorders were observed in either of these visits.

3. Discussion

Movement disorder is one of the most common signs of brain tumors, and its early recognition is of great importance for undertaking effective measures to treat the underlying cause. The presence of movement disorders during brain tumors may be explained by lacunar infarcts of the basal ganglia and their associated lesions, thalamic lesions and swelling of the surrounding tissue, external compression of adjacent structures, and blockage of the vascular supply to the basal ganglia. According to other reports, the compression of the midbrain caused by the tumor may be the reason behind the associated movement disorders [4].

In most cases of movement disorders, the lesion or mass exists externally. These lesions can be in the temporal, parietal, or frontal lobes. Furthermore, meningiomas are mostly responsible for such presentation, though movement disorders, including Parkinson's tremors, have also been reported in other tumors, such as glioma or metastases [4]. Subdural hemorrhage has also been reported as a cause of Parkinsonism [12, 13]. In the study by Wakai et al., meningioma of the anterior third ventricle was reported as a cause of parkinsonism [14]. Benincasa et al. reported a case of hemi-Parkinsonism in a patient with frontal meningioma in 2008 [15].

In our patient, based on the MRI, the hemichoreahemiballismus movement abnormalities could be due to compression or disruption of the extrapyramidal system, as damage to the extrapyramidal system leads to various movement disorders [16]. The extrapyramidal system is composed of several tracts (reticulospinal, vestibulospinal, rubrospinal, and tectospinal) and nuclei. It plays an essential role in maintaining posture and regulating involuntary motor functions. A part of its fibers is separated and descended through the contralateral side, while the remainder continues descending ipsilaterally. The rubrospinal and tectospinal tracts decussate at the midbrain region. In our case, the meningioma was located below the decussation of the fibers, which can be the reason why the patient's symptoms were ipsilateral. The mechanism behind the symptoms may be extrinsic compression of the extrapyramidal fibers by the meningioma, though direct mechanical pressure and/or torsion of the basal ganglia by the mass might also have caused the dysfunction of these nuclei [4]. Fortunately, our patient had an excellent response to surgery, with no movement disorders being observed during follow-up.

4. Conclusion

The present study reports the first case of movement disorder caused by a meningioma in the CPA. Although meningiomas are usually considered benign tumors, they can, as noted in the case report, exert mechanical mass effects on adjacent structures following gradual enlargement. This can lead to various movement disorders, even if the tumor is in an unusual location. Hence, all patients with movement disorders must be examined thoroughly, with the neurological examination being of utmost importance. The present case indicates the variety of causes and manifestations of movement disorders, particularly dystonia and hemiballismus secondary to benign meningioma, even in less common sites.

Ethical Considerations

Compliance with ethical guidelines

Written informed consent was obtained from the patient for publication of this case report (including images) following the de-identification of data. The study followed the ethical guidelines of the 1975 Declaration of Helsinki.

Funding

This research did not receive any grant from funding agencies in the public, commercial, or non-profit sectors.

Authors' contributions

Conception and design: Gholamreza Vadiee, Amir Rezakhah; Data collection: Zahra Eghlidos, Seyed Ali Hosseini; Data analysis and interpretation: Gholamreza Vadiee, Amir Rezakhah; Drafting the article: Zahra Eghlidos, Seyed Ali Hosseini; Critically revising the article: Zahra Eghlidos, Seyed Ali Hosseini, Gholamreza Vadiee, Amir Rezakhah; Reviewing the submitted version of the manuscript: Zahra Eghlidos, Seyed Ali Hosseini, Gholamreza Vadiee, Amir Rezakhah; Approving the final version of the manuscript: Zahra Eghlidos, Seyed Ali Hosseini, Gholamreza Vadiee, Amir Rezakhah.

Conflict of interest

The authors declared no conflict of interest

References

- Shaikh N, Dixit K, Raizer J. Recent advances in managing/ understanding meningioma. F1000Research. 2018; 7:F1000 Faculty Rev-490. [DOI:10.12688/f1000research.13674.1]
 [PMID] [PMCID]
- [2] Buetow MP, Buetow PC, Smirniotopoulos JG. Typical, atypical, and misleading features in meningioma. Radiographics. 1991; 11(6):1087-106. [DOI:10.1148/radiographics.11.6.1749851] [PMID]
- [3] Krauss JK, Nobbe F, Wakhloo AK, Mohadjer M, Vach W, Mundinger F. Movement disorders in astrocytomas of the basal ganglia and the thalamus. Journal of Neurology, Neurosurgery & Psychiatry. 1992; 55(12):1162-7. [DOI:10.1136/ jnnp.55.12.1162] [PMID] [PMCID]
- [4] Bhatoe H. Movement disorders caused by brain tumours. Neurology India. 1999; 47(1):40. https://neurologyindia. com/article.asp?issn=0028-3886;year=1999;volume=47;issue =1;spage=40;epage=2;aulast=Bhatoe

- [5] Ropper AH, Adams R, Victor M, Samuels MA. Adams and Victor's principles of neurology: McGraw Hill Medical; 2005. https://www.google.com/books/edition/Adams_and_ Victor_s_Principles_of_Neurolo/fsCfe040fOsC?hl=en
- [6] Piccolo I, Defanti CA, Soliveri P, Volontè MA, Cislaghi G, Girotti F. Cause and course in a series of patients with sporadic chorea. Journal of Neurology. 2003; 250(4):429-35. [DOI:10.1007/s00415-003-1010-7] [PMID]
- Bhidayasiri R, Truong DD. Chorea and related disorders. Postgraduate Medical Journal. 2004; 80(947):527-34.
 [DOI:10.1136/pgmj.2004.019356] [PMID] [PMCID]
- [8] Mencacci NE, Carecchio M. Recent advances in genetics of chorea. Current Opinion in Neurology. 2016; 29(4):486-95. [DOI:10.1097/WCO.00000000000352] [PMID] [PMCID]
- [9] Paraskevas GP, Vlachos GS, Vassilopoulou S, Anagnostou E, Spengos K, Zis V. Hypoglycemia-induced hemichorea in a patient with Fahr's syndrome. Neurological Sciences. 2012; 33(6):1397-9. [DOI:10.1007/s10072-012-1096-8] [PMID]
- [10] Ghika-Schmid F, Ghika J, Regli F, Bogousslavsky J. Hyperkinetic movement disorders during and after acute stroke: The Lausanne Stroke Registry. Journal of The Neurological Sciences. 1997; 146(2):109-16. [DOI:10.1016/S0022-510X(96)00290-0]
- [11] Hawley JS, Weiner WJ. Hemiballismus: Current concepts and review. Parkinsonism & Related Disorders. 2012; 18(2):125-9. [DOI:10.1016/j.parkreldis.2011.08.015] [PMID]
- [12] Syndyk R, Khan I. Parkinsonism due to subdural hematoma. Journal of Neurosurgery. 1983; 58(2):298-9. [DOI:10.3171/ jns.1983.58.2.0298] [PMID]
- [13] Turjanski N, Pentland B, Lees AJ, Brooks DJ. Parkinsonism associated with acute intracranial hematomas: An [18F] dopa positron-emission tomography study. Movement Disorders. 1997; 12(6):1035-8. [DOI:10.1002/mds.870120630] [PMID]
- [14] Wakai S, Nakamura K, Niizaki K, Nagai M, Nishizawa T, Yokoyama S, et al. Meningioma of the anterior third ventricle presenting with parkinsonism. Surgical Neurology. 1984; 21(1):88-92. [DOI:10.1016/0090-3019(84)90408-7]
- [15] Benincasa D, Romano A, Mastronardi L, Pellicano C, Bozzao A, Pontieri FE. Hemiparkinsonism due to frontal meningioma. Acta Neurologica Belgica. 2008; 108(1):29-32. https:// www.actaneurologica.be/pdfs/2008-1/07-Benincasa%20 et%20al.pdf
- [16] Lee J, Muzio MR. Neuroanatomy, extrapyramidal system. In: StatPearls [Internet]. Treasure Island (FL): StatPearls Publishing; 2022. [PMID]