Case Report A Rare Scenario of Acute Traumatic Thoracic Disc Herniation and Review of the Literature

Abolfazl Rahimizadeh¹, Zahed Malekmohammadi¹, Walter Williamson¹, Mahan Amizadeh¹

1. Pars Advanced and Minimally Invasive Medical Manners Research Center, Pars Hospital, Iran University of Medical Sciences, Tehran, Iran.



Citation Rahimizadeh A, Malekmohammadi Z, Williamson W, Amizadeh M. A Rare Scenario of Acute Traumatic Thoracic Disc Herniation and Review of the Literature. Iran J Neurosurg. 2022; 8:E12. http://dx.doi.org/10.32598/irjns.8.12

doi) http://dx.doi.org/10.32598/irjns.8.12



Article info:

Received: 10 Apr 2022 Accepted: 23 Aug 2022 Available Online: 30 Oct 2022

Keywords:

Thoracic spine, Thoracic disc, Transthoracic, Transfacet, Traumatic disc

ABSTRACT

Background and Importance: Sequestrated thoracic disc herniation after a traumatic event without an apparent spinal fracture or dislocation is an extremely rare scenario.

Case Presentation: Evaluation of an elderly female with acute paraparesis secondary to a fall down to the ground revealed a right-sided extruded disc at the level of T10-T11. At 6-month follow-up, she made a dramatic recovery following an appropriate surgical intervention.

Conclusion: With occurrence of acute paraparesis following a traumatic event, MRI of the vertebral column is necessary, even in the absence of tomographic evidence of fracture-dislocation.

* Corresponding Author:
Abolfazl Rahimizadeh, MD.
Address: Pars Advanced and Minimally Invasive Medical Manners Research Center, Pars Hospital, Iran University of Medical Sciences, Tehran, Iran.
Tel: +98 (912) 322-6149
E-mail: a_rahimizadeh@hotmail.com

.....

Highlights

• Acute Thoracic Disk Herniation (TDH) after a traumatic injury is a relatively rare scenario, with few cases reported in the literature.

• In presence of neurological deficit after traumatic events, total spine MRI (Magnetic Resonance Imaging) is justified, even in the absence of fracture-dislocation in plain radiographs or total spine multi-directional CT scan.

• In the case of sequestrated thoracic disc herniation, transfacet pedicle-sparing is the method of choice for discectomy.

Plain Language Summary

An old woman with acute paraparesis secondary to a falling down had a right-sided extruded disc at the level of T10-T11. After 6 months, she recovered very well after an appropriate surgical intervention. Following an acute paraparesis after a traumatic event without evidence of fracture-dislocation, thoracic MRI should be performed to rule out the possibility of epidural hematoma or a sequestrated disc.

1. Background and Importance

n acute traumatic disc herniation without a serious fracture or dislocation is a rare medical event and most often occurs within lumbar and cervical regions [1-8]. However, its occurrence in the thoracic spine is extremely

rare [9-12]. This can logically be attributed to the support and protection afforded by the rib cage.

Herein, we present a new case with traumatic sequestrated disc at T10-T11 level documented with Magnetic Resonance Imaging (MRI) who was surgically managed with success. After a thorough review of the published medical literature, we found that currently presented case is the 5th reported case with this specific scenario (Table 1).

2. Case Presentation

A 72-year-old female was presented to a local hospital after suffering a fall injury because of losing balance in the bathroom. She slipped and then fell to the ground on her buttock and backbone. While trying to stand up, she immediately became aware of an apparent bilateral lower limb weakness which was more prominent on the right side. She was subsequently transferred to a local hospital where she was conservatively managed after clinically diagnosed with spinal shock considering her normal thoracolumbar radiographs (Figure 1). Two days later at the request of her relatives, she was referred to our facility (Pars Hospital, Tehran, Iran). On admission, we faced an obese woman with high Body Mass Index (BMI: 36Kg/m²). Neurologically, the weakness of both lower extremities (Frankel Grade C) was more

Table 1. Information about the traumatic thoracic discs reported in the literature including: age sex , etiology, level of injury , clinical picture, surgical procedure and outcome

Author	Year	Sex	Age	Cause	Clinical Presentation	Level of Injury	Surgical procedure	Outcome
Fuentes, et al. [12]	2001	М	39	Motor cycle accident	Paraplegia	T9-T10	Costotransversectomy	Poor
Ogrenci, et al. [11]	2019	М	24	Car accident	Paraplegia	T12-L1	Facetectomy & laminectomy	Good
Rahimizadeh, et al. [14]	2016	М	75	Fall	Paraparesis	T10-T11	Transfacet pedicle sparing	Good
Valluzzi, et al. [9]	2021	М	53	Fall	Paraparesis	T9-T10	Spontaneous regression	Good
Current case	2022	F	72	Fall	Paraparesis	T10-T11	Transfacet pedicle sparing	Good



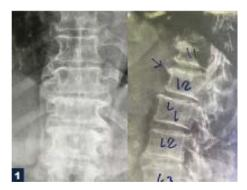

Figure 1. Thoracolumbar Anteroposterior (AP) and latera radiographs. Note that there is no sign of fracture-dislocation.



prominent on the patient's right side. This was associated with hyperactive reflexes and right Babinski sign. A vague sensory deficit at the level of the umbilicus was found.

An MRI undertaken as the second diagnostic tool showed a relatively large right-sided mass anterolateral to the dural sac with mixture of high and low Signal Intensity (SI) on T2-weighted axial images (Figure 2a). Sagittal T2-weighted MRI indicated an isointense mass with upward migration at the level of T10-T11 compatible with sequestrated disc fragment (Figure 2b).

In surgical intervention, the initial step involved a right T10 and T11 segmental pedicle screw insertion. In the next step, subsequent to T10-T11 interlaminar laminectomy, the corresponding disc space and the sequestrated fragments were approached via the right transfacet pedicle-sparing corridor. There, one large and several smaller sequestrated disc fragments embedded below the dura mater were discovered and successfully re-

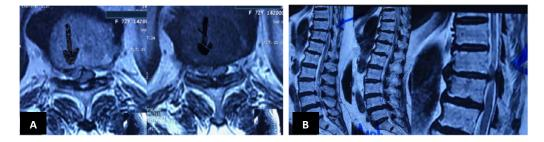

Figure 2. MRI of the patient 3 days after trauma



A: Axial T2-weighted image, note an extradural right-sided mass with high and low signal intensity, compatible with sequestrated disc fragment; b: T2-weighted sagittal MRI demonstrating T10-T11 sequestrated disc fragment migrated up, note severe spinal cord compromise

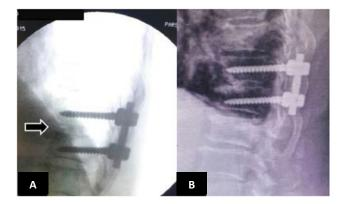

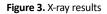

A: Intraoperative fluoroscopy, note interbody graft (black arrow); B: lateral thoracolumbar lateral X-ray 5 days after surgery



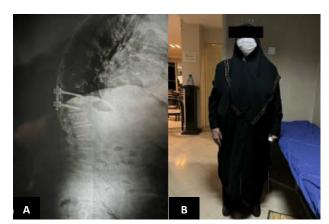

Figure 4. Evaluation at 6-month follow-up

A: lateral thoracolumbar standing radiograph; B: Photograph of the patient after her return to normal activities



moved. This was followed by discectomy and interbody fusion with an iliac allograft. Assembling the rods and thightening the nuts in compression were concluding steps of surgical intervention (Figure 3a).

Postoperative thoracic spine plain radiographs showed the integrity of the metal construct and interbody graft (Figure 3b). At 3-wek follow-up, she could hardly ambulate with walker. Hopefully, at the 6-month follow-up, she could walk normally (Frankel Grade of E) and her standing lateral radiograph was acceptable (Figure 4).

3. Discussion

Thoracic disc herniations account for roughly 0.25%-075% of all disc ruptures [13]. Within this region of spinal column, the offending pathologies are generally the formation of the hard discs and the osteophytes which are the final and detrimental consequences of a chronic degenerative scenario [13, 14]. Such pathological anomalies stand in stark contrast to sequestrated soft disc herniations which occur less frequently and within a relatively short period of time [9-12]. On extremely rare occasions, a pure sequestrated soft disc herniation might occur subsequent to a traumatic event without an apparent vertebral fracture or dislocation [1-8]. The occurrence of traumatic disc herniations in thoracic spine is extremely rare and confined to only four previously published cases [9-12].

On MRI, acute traumatic disc Signal Intensity (SI) depends on the water content of the sequestrated disc. The signal intensity of the disc fragment varies from low to high on T2-weighted images. The SI of a traumatic sequestrated disc might be so high that easily be misdiagnosed as an epidural hematoma [5, 8]. Historically, spontaneous regression of a sequestrated thoracic disc herniation has been advocated for the patients with mild neurological deficit [9]. However, for acute Thoracic Disc Herniation (TDH) with neurological deficit, surgery via transfacet pedicle-sparing approach seems to be the most appropriate option [10, 13-15]. Favorable outcomes depend on early diagnosis and timely surgical intervention.

4. Conclusion

This case highlights the value of emergency MR imaging for patients who have sustained a traumatic spinal cord injury. With consideration of the sequestrated texture of the disc in traumatic TDH; the transfacet pedicle-sparing approach is the choice for removal of the offending pathology.

Ethical Considerations

Compliance with ethical guidelines

The authors certify that they have obtained all appropriate patient consent forms. In the form, the patient has given her consent for the images and other clinical information to be reported in the journal.

Funding

This research did not receive any grant from funding agencies in the public, commercial, or non-profit sectors.

Authors' contributions

All authors equally contributed to preparing this article.

4

Conflict of interest

There are no conflict of interest.

Acknowledgements

The authors acknowledge the patient for her consent to report her medical information.

References

- [1] Kotilainen EM, Kärki T, Satomaa OK. Traumatic cervical disc herniation-tetraparesis in a patient kicked by a horse. Acta Orthopaedica Scandinavica. 1997; 68(2):176-7. [DOI:10.3109/17453679709004003] [PMID]
- [2] Hayes KC, Askes HK, Kakulas BA. Retropulsion of intervertebral discs associated with traumatic hyperextension of the cervical spine and absence of vertebral fracture: An uncommon mechanism of spinal cord injury. Spinal Cord. 2002; 40(10):544-7. [DOI:10.1038/sj.sc.3101344] [PMID]
- [3] Bucciero A, Carangelo B, Cerillo A, Gammoone V, Panagiotopoulos K, Vizioli L. Myeloradicular damage in traumatic cervical disc herniation. Journal of Neurosurgical Sciences. 1998; 42(4):203-11. [PMID]
- [4] Ando T, Mimatsu K. Traumatic lumbar disc herniation: A case report. Spine. 1993;18(15):2355-7. [DOI:10.1097/00007632-199311000-00040] [PMID]
- [5] Song K-J, Lee K-B, Kim D-Y, Lee SY. A traumatic disc herniation mimicking an epidural hematoma in a young adult - a case report. Neurosurgery Quarterly. 2012; 22(2):81-3. [DOI:10.1097/WNQ.0b013e31823452e3]
- [6] Lee HW, Kwon YM. Traumatic intradural lumbar disc herniation without bone injury. Korean Journal of Spine. 2013; 10(3):181-4. [DOI:10.14245/kjs.2013.10.3.181] [PMID] [PMCID]
- [7] Kil JS, Park JT. Posterior epidural herniation of a lumbar disk fragment at L2-3 that mimicked an epidural hematoma. Korean Journal of Spine. 2017; 14(3):115-7. [DOI:10.14245/ kjs.2017.14.3.115] [PMID] [PMCID]
- [8] Basile L, Brunasso L, Gerardi RM, Maugeri R, Iacopino DG, Gulì C, et al. Traumatic lumbar disc extrusion mimicking spinal epidural hematoma: Case report and literature review. Surgical Neurology International. 2020; 11:348. [DOI:10.25259/SNI_407_2020] [PMID] [PMCID]
- [9] Valluzzi A, Sorenson T, Nasi D, Acciarri N Palandri G, Pavesi G. Spontaneous regression of a giant traumatic herniated thoracic disk: A case report and review of the literature. Journal of Neurological Surgery. Part A, Central European Neurosurgery. 2021; 82(2):182-5. [DOI:10.1055/s-0040-1712501] [PMID]
- [10] Rahimizadeh A, Sami SH, Rahimizadeh S, Williamson WL, Amirzadeh M. Acute traumatic sequestrated thoracic disc herniation: A case report and review. Surgical Neurology International. 2021; 12:108. [DOI:10.25259/SNI_941_2020] [PMID] [PMCID]

- [11] Ogrenci A, Koban O, Yilmaz M, Yaman O, Dalbayrak S. Traumatic sequestrated thoracic disc herniation; A case report.Turk Neurosurg. 2019; 29(6):954-6. [Link]
- [12] Fuentes S, Metellus P, Dufour H, Grisoli F. Traumatic thoracic disc herniation: Case illustration. Journal of Neurosurgery. 2001; 95(S 2):276. [DOI:10.3171/spi.2001.95.2.0276] [PMID]
- [13] Russell T. Thoracic intervertebral disc protrusion: Experience of 67 cases and review of the literature. British Journal of Neurosurgery. 1989: 3(2):153-60. [DOI:10.3109/02688698909002790] [PMID]
- [14] Rahimizadeh A. Thoracic disc herniation: 20 years experience in 82 cases. Global Spine Journal. 2016; 6(S 1):S-0036. [DOI:10.1055/s-0036-1582866]
- [15] Stillerman CB, Chen TC, Day JD, Couldwell WT, Weis MH. The transfacet pedicle-sparing approach for thoracic disc removal: Cadaveric morphometric analysis and preliminary clinical experience. Journal of Neurosurgery. 1995; 83(6):971-6. [DOI:10.3171/jns.1995.83.6.0971] [PMID]